



Nevus Sebaceus

Pearls

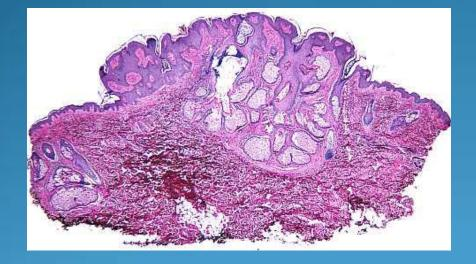

 Acanthosis with attached sebaceous glands

May have underlying apocrine glands